

FIG. 1

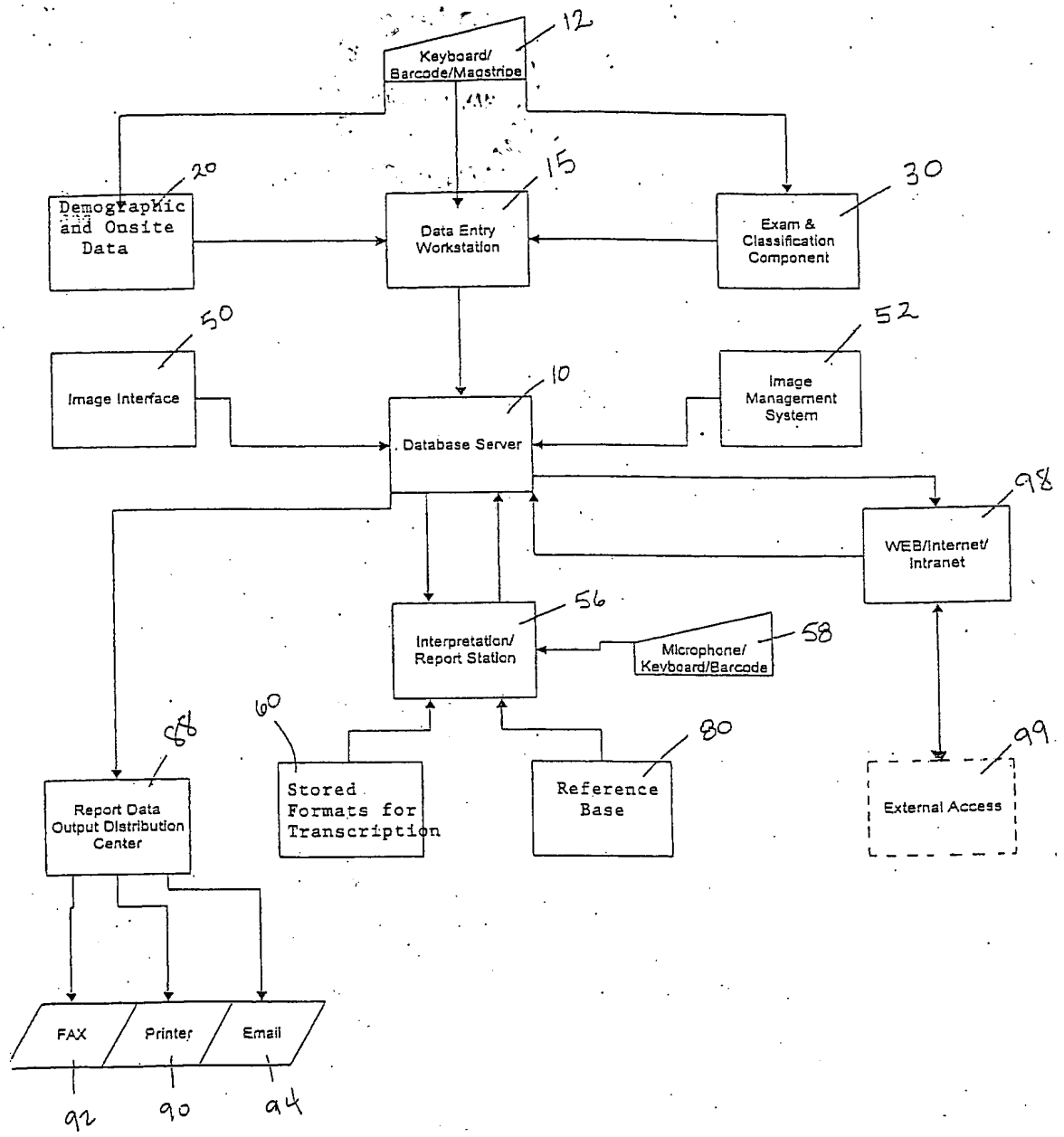

Figure 1

RAMS - Lapointe, Mark W - 5551212 10/06/2000 00:00

File Edit Exam Personnel Tools Window Help

New Save Print Log Out Close X Edit Exams

Patient:

Select an exam from the list on the left, assign procedures to the exam from the list below

Requesting No: 5551212

Ref: By: ml

Req Location: Outpatient

Referred By: Pressly, Jennings Dr

Exam Date: 10/6/00 12:00:00 AM

Read Date: 9/26/00 10:41:13 AM

Clinical Notes: Stomach Pain

CT Scan

Mammogram 30

MRI

Nuclear Med

Ultrasound

X-Ray 42

ABDOMEN FLAT AND UPRIGHT

abdominal series

Acromioclavicular Joint

Additional views, mammogram

Ap Chest

BA ENEMA

BE W AIR CONTRAST

Bilateral Ankles

Bilateral Elbows

Bilateral Feet

Bilateral Femurs

Bilateral Hands

Bilateral Heels

Alford, Darrell

Barnett, Edna

Blackwell, Ella

Carroll, Fay

Deal, Donna

Edwards, Shareon

Gingrass, Richard

Kelly, Maida

Lapointe, Mark W 34

5551212 10/06/2000 00:00

Pearson, Larry

Procedures: Abdominal series Pending 46

Date Requested: 9/26/00 10:41:13 AM 9/26/00 10:59:49 AM

Status Modified

Version: 2.11.12

Figure 3

<p>STATUS: 11/06/2000 15:55:12 10/16/2000 00:00</p> <p>ALL ACTIONS: [Icons]</p> <p>UnRead [] Even View []</p>		<p>Images []</p> <p>One Touch Reporting []</p> <p>Send []</p>	
<p>Patient: [Redacted]</p> <p>Alford, Darrell</p> <p>Bartlett, Edna</p> <p>Blackwell, Ella</p> <p>Carroll, Ray</p> <p>Deal, Donna</p> <p>Edwards, Shareon</p> <p>Gingrass, Richard</p> <p>Kelly, Maida</p> <p>Lapointe, Mark W</p> <p>Pearson, Larry</p>		<p>ABDOMINAL SERIES: Abdominal series examination demonstrates clear lung fields. The bowel gas pattern is unremarkable with normal definition of the psoas margins. Flank stripes appear well defined. Bony structures are intact as visualized. No evidence of free air accumulation or abnormal bowel gas collection is detected.</p> <p>Impression: Abdominal series within normal limits.</p>	
<p>Procedures: []</p> <p>Abdominal series Pending</p>		<p>Images []</p> <p>Figure 4</p>	

68

54

40

44

Figure 5

Figure 6

RAMS - (Edit Tree)

File Edit Exam Personnel Tools Windows Help

New

Open

Save

Print

Close

Find

Find Again

Undo

Redo

Copy

Paste

Remove

Move

Rename

Reveal

Abdomen

Normal Abdomen

Normal Abdominal series

Small bowel obstruction

Partial small bowel obstruction

Ileus

Probable ileus

Abdominal Ultrasound

Abdominal CT

Abdominal CT Scan

Chest

Cranial CT

Extremity CT

Gastrointestinal

Genitourinary

Head and Neck

Interventional and Vascular

Lower Extremity

Mammograms

MRI

Nuclear Medicine

Spine

Spine CT

Ultrasound

Upper Extremity

Operative Fluoroscopy

Procedures \ Notes

84

Normal Abdominal series

ABDOMINAL SERIES-Abdominal series examination demonstrates clear lung fields. The bowel gas pattern is unremarkable with normal definition of the psoas margins. Flank stripes appear well defined. Bony structures are intact as visualized. No evidence of free air accumulation or abnormal bowel gas collection is detected.

Impression: Abdominal series within normal limits.

86

Add New

Sibling

Child

10/26/2000

INS

10/26/2000

Version 2.1.12

Figure 7

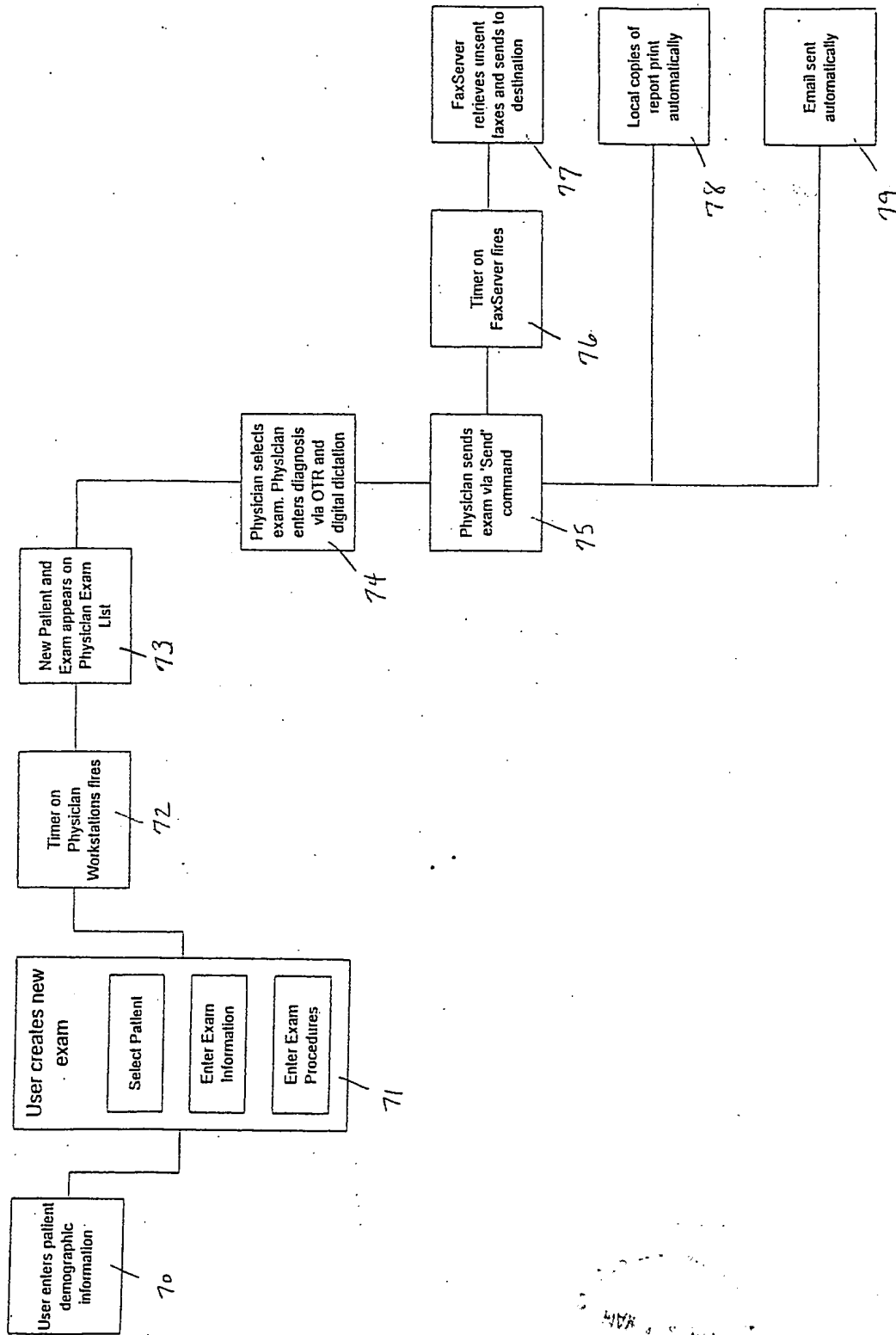

Figure 8